



Mahatma Gandhi Dental College & Hospital

MAHATMA GANDHI UNIVERSITY OF MEDICAL SCIENCES & TECHNOLOGY, JAIPUR

(Sponsoring Body : India Education Trust)

RIICO Institutional Area, Sitapura, Tonk Road, JAIPUR - 302 022 (Raj.) INDIA

Phone : 0141-2770300, 3292139 • Fax : 0141-2770326

email : principal.dental@mgumst.org

No. MGDCH/CDE/DCR/2025/04

Date 03/03/2025

29th DENTAL COMBINED ROUND (DCR)

on

“Rehabilitation of Cleft Lip and Palate”

Department of Orthodontics & Dentofacial Orthopedics

Speakers

Dr. Harshita Gautam

PG Resident (III MDS)

Dept. of Orthodontics & Dentofacial Orthopedics

Dr. Richa Sharma

PG Resident (II MDS)

Dept. of Orthodontics & Dentofacial Orthopedics

Under the Guidance of

Dr. Kamal Bajaj

Prof. and Head

Dept. of Orthodontics & Dentofacial Orthopedics

Moderator

Dr. Siddharth Mehta

Professor

Dept. of Orthodontics & Dentofacial Orthopedics

Chairperson

Dr. M. L. Swarankar

Emeritus Chairperson

MGUMST

Wednesday, March 5th 2025, at 02.00pm-03.00pm

Venue: LT-1, MGDCH

All HODs, Faculty members and Residents of Mahatma Gandhi Dental College and Hospital, Jaipur must attend the DCR in LT-1 at 2.00 pm sharp. 30th DCR will be conducted on 19th March, 2025 by Dept. of Prosthodontics, Crown & Bridge.

Dr. Achal Gulati

President cum Vice Chancellor
MGUMST

Dr. V. K. Kapoor

Pro. Vice Chancellor
MGUMST

Dr. Narendra Padiyar U.

Principal & Dean
MGDCH

Dr. Anshuman Jamdade

Professor and Head
Dept of Oral Medicine & Radiology,
Convenor, DCR

Copy to-

1. PS to the Chairperson, MGUMST
2. PS to the President, MGUMST
3. PS to the Pro-President, MGUMST
4. Principal & Controller, MGMC&H
5. Principal & Controller, MGDCH
6. Principal Adviser to Chairperson, MGUMST
7. Medical Superintendent, MGH
8. Heads of the Departments-Medical College
9. Heads of the Departments-Dental College
10. Director, IQAC, MGUMST
11. Co-Ordinator, IQAC, MGDCH
12. Mr. Virendra Pareek, Director (Marketing) & PRO
13. Incharge, Auditorium
14. Office copy

Kamal Bajaj
Dr. Kamal Bajaj
Prof. & Head, Orthodontics & Dentofacial Orthopedics
Mahatma Gandhi Dental College & Hospital, Jaipur
RSUC - A-0067



Mahatma Gandhi Dental College & Hospital

MAHATMA GANDHI UNIVERSITY OF MEDICAL SCIENCES & TECHNOLOGY, JAIPUR

(Sponsoring Body : India Education Trust)

RIICO Institutional Area, Sitapura, Tonk Road, JAIPUR - 302 022 (Raj.) INDIA

Phone : 0141-2770300, 3292139 • Fax : 0141-2770326

email : principal.dental@mgumst.org

Academic Event Report

29th Dental combined Round

Date: 05-03-25

S.No.	Event Report
1.	Name & Level of Event- 29 th Dental combined round (DCR)
2.	Background/ Introduction- “Rehabilitation of Cleft Lip and Palate”
3.	Venue: LT1, MGDCH
4.	Sponsors: Nil
5.	Inauguration: Dr. Narendra Padiyar, Principal and Dean, MGDCH was the chairperson for this event.
6.	Speaker/Judges/Chairman/Panel Team- Dr. Harshita Gautam (PG Resident) Dr. Richa Sharma (PG Resident) Dr. Kamal bajaj (Prof. And Head, Orthodontics - Expert Panel) Dr. Siddharth Mehta (Prof., Orthodontics- Moderator)
7.	Participants & Delegates: Faculty and postgraduate students
8.	Prize Distribution etc: Nil
9.	Valedictory Ceremony: Certificate of appreciation was presented to the speakers
10.	Highlights of the Event : Nil
11.	Geo-tagged Photograph: Attached

Kamal
Dr. Kamal Bajaj
Prof. & Head, Orthodontics & Dental Facial Orthodontics
Mahatma Gandhi Dental College & Hospital, Jaipur
RSUC - A-0017

Dr. Kamal Bajaj

Professor and Head, Department of Orthodontics, MGDCH, Jaipur.



Kanur
Dr. Kamal Bajaj
 Prof. & Head, Orthodontics & Dentofacial Orthognathic Surgery
 Mahatma Gandhi Dental College & Hospital, Jaipur
 RSDC - A-0087

DENTAL COMBINED ROUND

Rehabilitation of Cleft lip and Palate

Department of Orthodontics and Dentofacial Orthopaedics

Presenters:

Dr. Harshita Gautam
Dr. Richa Sharma

Moderator:

Dr. Siddharth Mehta
(Professor)

Under Guidance of:

Dr. Kamal Bajaj
(Professor &
Head of Department)

INTRODUCTION

Cleft of the lip and/or the palate (CL $\pm$ P) is a congenital birth defect, which is characterised by complete or partial clefting of the lip and/or the palate due to non-fusion of the facial processes.

CLEFT OF LIP OR PRIMARY PALATE



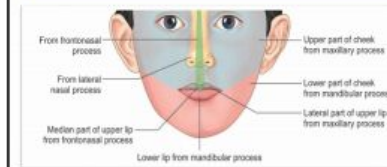

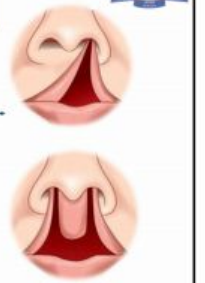

Chapter 11, Indrani Singh's Human Embryology, Ed. 11

CLEFT OF SECONDARY PALATE



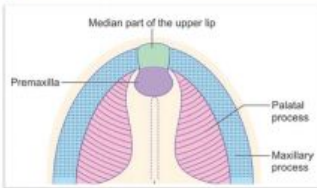

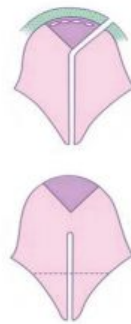

Chapter 11, Indrani Singh's Human Embryology, Ed. 11

MOLECULAR BASIS OF CL/P

Non-Syndromic CL/P

- Bone morphogenetic protein 1-9
- Distal less box 1-6
- Fibroblast growth factor
- Sonic hedgehog
- Transforming growth factor beta 1-3

Syndromic CL/P

- SRY BOX 9 :
Pierre Robin Sequence
- TREACLE RIBOSOME BIOGENESIS FACTOR 1 :
Treacher Collins Syndrome
- INTERFERON REGULATORY FACTOR 6:
Van der Woude Syndrome

Chapter 2, Orthodontics: Current Principles and Techniques, Grimes, Edition 7

Gene Therapy : Areas of current research and future perspectives

In utero gene therapy for the correction of cleft lip and palate is a promising field of research but is in the early stages.

- TGF-beta 3 Rescue (involved in palatal fusion and Syndromic Clefts)
- Sonic Hedgehog Signaling (involved in Palatal fusion)
- Modulation of Wnt Signaling Pathway (involved in mesoderm formation and craniofacial development).
- CRISPR/Cas 9 (Clustered Regularly Interspaced Short Palindromic Repeats and (CRISPR-associated protein 9) gene editing system

Molecular Diagnostics and In Utero Therapeutics for Orofacial Clefts, Journal of Dental Research 2018

ETIOLOGY

Approx. 40 % CL+/-
Palate cases are Genetic.

Approx. 20 % Cleft
Palate cases are Genetic.



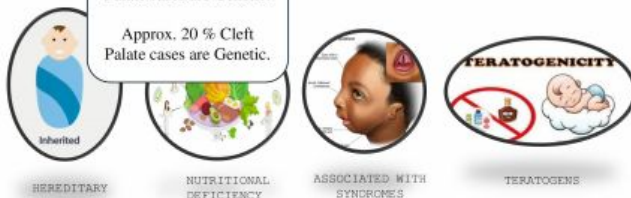

Orthodontics: Diagnosis and Management of Malocclusion and Dentofacial Deformities THIRD EDITION, OP: Kharbanda

ETIOLOGY



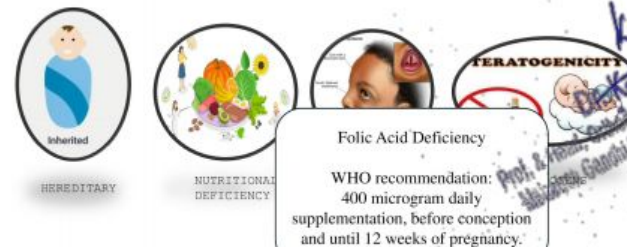

Orthodontics: Diagnosis and Management of Malocclusion and Dentofacial Deformities THIRD EDITION, OP: Kharbanda

ETIOLOGY

Van Der Woude syndrome
is the most common



Orthodontics: Diagnosis and Management of Malocclusion and Dentofacial Deformities THIRD EDITION, OP: Kharbanda



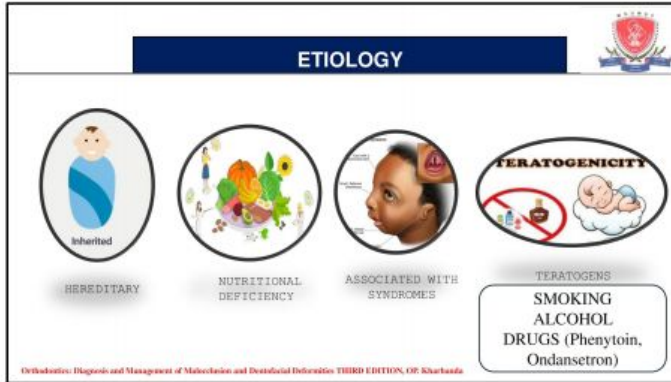

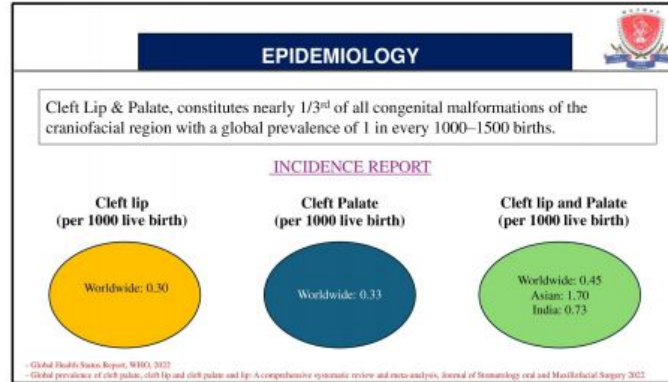

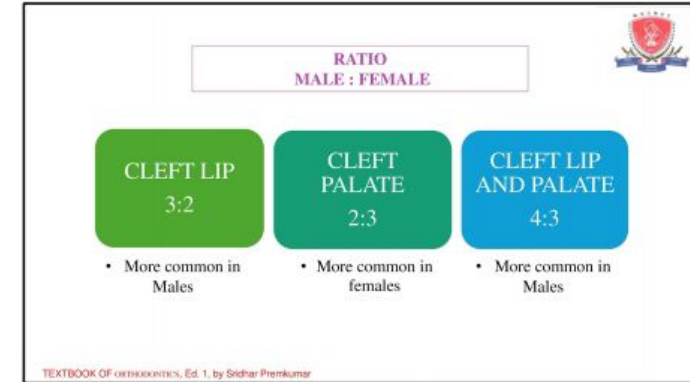

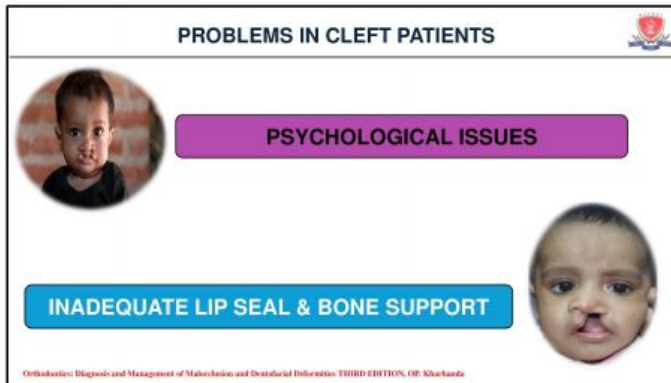

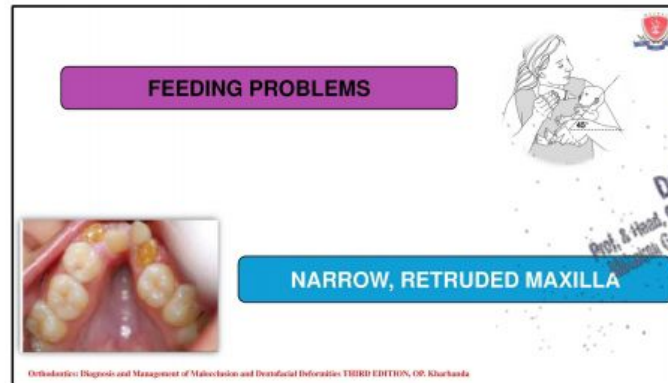

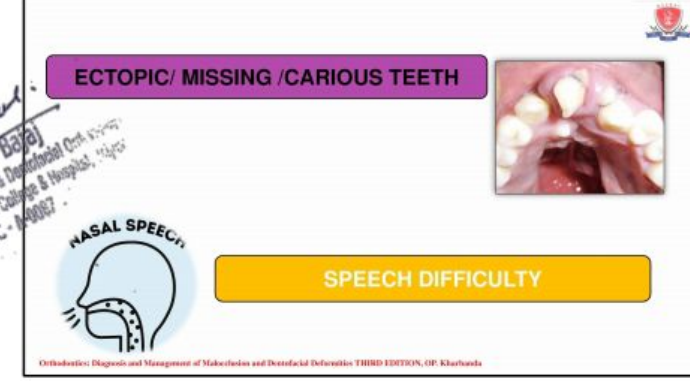

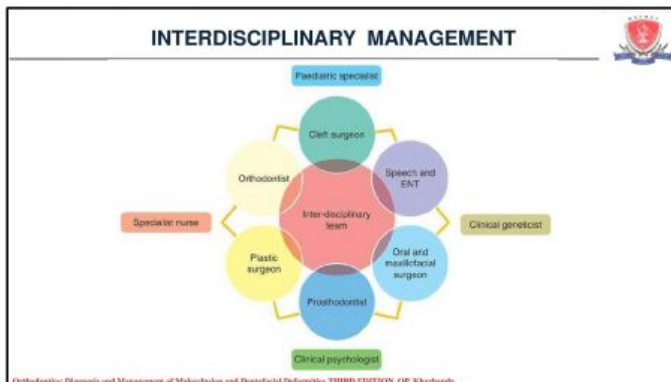

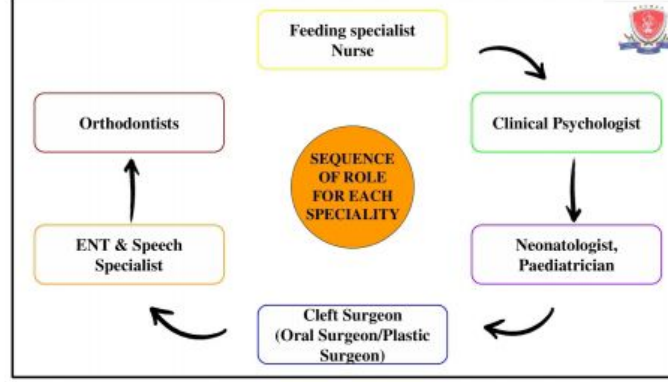

- ### CLASSIFICATION
- There are many classifications for Cleft, like:
- Davis & Ritchie
 - Victor Veau
 - Kernahan's Striped Y
 - ACPA (American Cleft Palate-Craniofacial Association)
 - LAHSHAL
 - AIIMS
 - Indian (Balakrishnan) Classification
- Orthodontics: Diagnosis and Management of Malocclusion and Dentofacial Deformation THIRD EDITION, OP. Kharbanda

Original Article

Classification Systems of Cleft Lip, Alveolus and Palate: Results of an International Survey

Ruben Houkes, MD¹, Johannes Smit, MD¹, Peter Mossey, BDS, PhD², Peter Don Griot, MD, PhD¹, Martin Persson, PhD³, Amanda Neville, PhD⁴, Edwin Ongkosuwo, DDS, PhD⁵, Tom Slieman, MD, MPH⁶, and Corstiaan Breugem, MD, PhD¹

ACPA
American Cleft Palate Association

The Cleft Palate Journal
2023, Vol. 88(3) 189-196
© 2023 American Cleft Palate Association
DOI: 10.1177/00099223231187368
sagepub.com/journalsPermissions.nav
jcp.sagepub.com/home/jcp

According to the results of this International Survey, **LAHSHAL** could be the most suited universal classification system, due to its extensiveness, relatively high implementation rate and convenient usage.

LAHSHAL CLASSIFICATION

Incomplete Clefts are denoted by Small Letters
Complete Clefts are denoted by Capital Letters
If there's No cleft, it's denoted by a DOT

L A H S H A L
Lip Alveolus Hard palate Soft palate Hard palate Alveolus Lip
RIGHT LEFT

Schedule and timing protocol of Cleft care

Age	0m	3m	6m	9m	1y	2y	3y	4y	5y	6y	7y	8y	9y	10y	11y	12y	13y	14y	15y	16y	17y	18y	
Palate obturator/feeding appliance																							
Primary cleft lip surgery																							
Palate repair																							
Tympanostomy tube																							
Speech therapy/charyngoplasty																							
Bone grafting																							
Orthodontics																							
Orthodontics, Orthognathic surgery and rhinoplasty																							

m: Months; y: Years

MILLARD RULE OF 10
AGE : 10 WEEKS
WEIGHT : 10 POUNDS
HEMOGLOBIN : 10 gm%

Type of Care	Specialist
Psychological counseling	Psychologist Counselors at Cleft Clinics
Feeding & nutrition	Pediatrician Feeding specialist nurse
Cleft lip and palate repair	Cleft Surgeon
Speech therapy	Speech-Language Pathologists
Alveolar bone grafting & Orthognathic Surgery	Oral and Maxillofacial Surgeons
Dental problems	Dental Specialists (Orthodontists for Correction of Malocclusion)

ORTHODONTIC MANAGEMENT

GROWING — GROWTH MODIFICATION — FACEMASK

Dr. Kamal Bajaj
Prof. & Head, Orthodontics & Maxillofacial Orthognathic Surgery
Mahatma Gandhi Dental College & Hospital, Meerut
RSUC - A-0052

ORTHODONTIC MANAGEMENT

GROWING — GROWTH MODIFICATION — FACEMASK

NON-GROWING — ORTHOGNATHIC SURGERY — DISTRACTION OSTEOGENESIS

ORTHOGNATHIC SURGERY

MAXILLARY ADVANCEMENT
MANDIBULAR SETBACK
COMBINATION

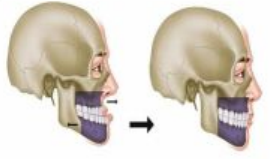

ORTHOGNATHIC SURGERY

MAXILLARY ADVANCEMENT
MANDIBULAR SETBACK
COMBINATION

DISTRACTION OSTEOGENESIS

- Large Advancements i.e. >5 mm
- Significant soft tissue



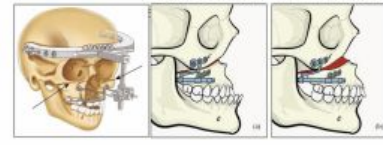

CASE PRESENTATION

CASE REPORT - 1

GENERAL INFORMATION

- Age : 9 yr
- Gender: Female
- Address: Jaipur
- Year: 2016



Chief complaint

- The patient complained of irregularly placed upper front teeth.



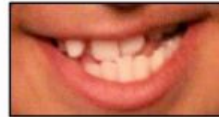

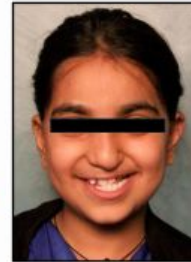

History

Pre-natal history	Maternal anemia
Past medical and dental history	The patient had feeding difficulties, delayed teething, and missing teeth in the cleft area. The family received guidance on oral hygiene practices. Lip closure surgery performed when 3 months old. Cleft lip and Palate surgery when 3 years old.
Family history	No history of cleft in other family members.

General physical examination

Height	5ft. 4 inches
Weight	45 kgs
Build	Mesomorphic

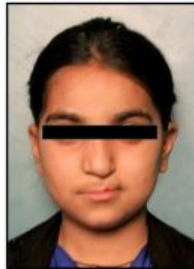

Extra Oral examination

Cephalic Index = 76.5%

Shape of head	Mesocephalic
---------------	--------------

1. Between 80 and 84.9% - Brachycephalic
2. Between 70 and 74.9% - Dolichocephalic
3. Between 75 and 80% - Mesocephalic



Extraoral Examination

Particulars	Observations
Nasolabial angle	Increased



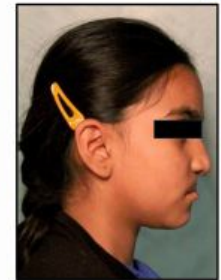

Extraoral Examination

Particulars	Observations
Profile	Concave



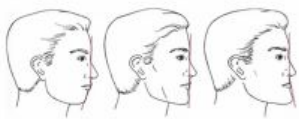

Convex Straight Concave



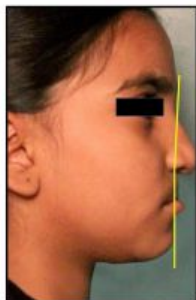

Extraoral Examination

Particulars

FMA (Frankfort Mandibular Plane Angle)

Observation

Increased



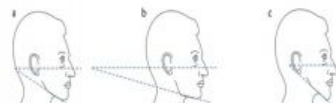

Average

Horizontal



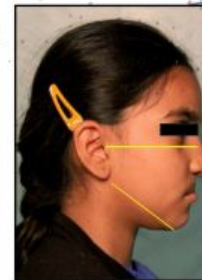

Extraoral Examination

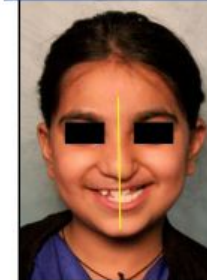

MIDLINE Upper dental midline doesn't coincide with facial midline which is shifted towards patient's left side by 2mm.



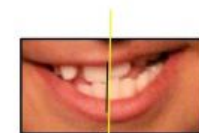

Radiographic Investigation

OPG



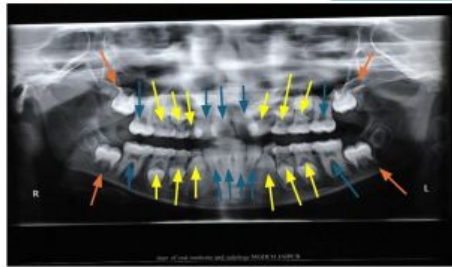

• Number of teeth present: $\frac{6EDC21}{6EDC21}$ $\frac{1CDE6}{12CDE6}$ Missing 22 Unerupted

Intraoral Examination



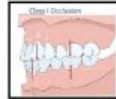

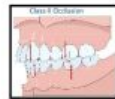

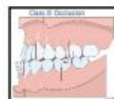

Molar relationship
Canine relationship

Right- Class I

Left- Class I

Right- cannot be observed

Left- cannot be observed

- 4mm

Reverse Overjet



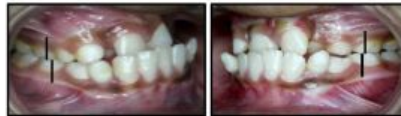

Cephalometric

PARAMETER	MEA N	PRE E	INFERENCE
Upper Incisors to N-A (angle)	22°	18°	Retroclined upper incisors
Upper Incisor to N-A (mm)	4mm	3mm	Retruded position of upper incisors



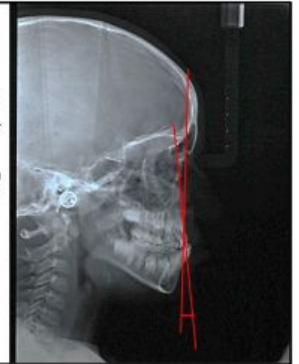

Cephalometric

ANGLES	MEA N	PRE	INFERENCE
POSITION OF MAXILLA			
SNA	82°	78°	RETROGNATHIC MAXILLA



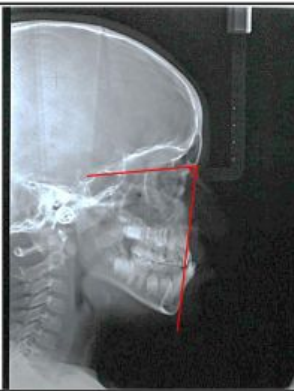

Cephalometric

ANGLES	MEA N	PRE	INFERENCE
POSITION OF MANDIBLE			
SNB	80°	80°	NORMAL MANDIBLE



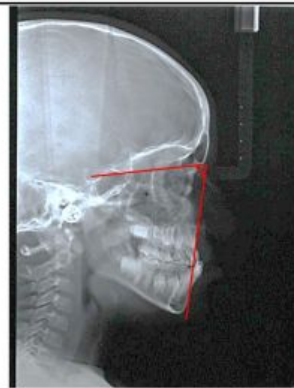

Cephalometric

ANGLES	MEAN	PRE	INFERENCE
MAXILLO-MANDIBULAR RELATION			
ANB	2°	-2°	CLASS III SKELETAL PATTERN



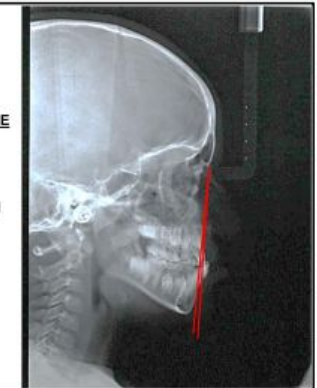

Cephalometric

PARAMETER	MEAN	PRE	INFERENCE
MAXILLO-MANDIBULAR RELATION			
WITS appraisal	0mm	-3mm	CLASS III SKELETAL PATTERN



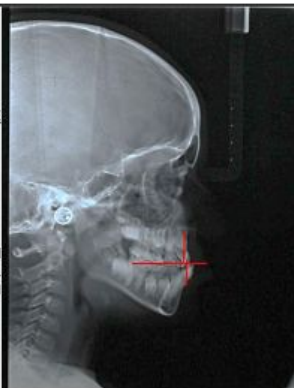

Cephalometric

ANGLES	MEAN	PRE	INFERENCE
SKELETAL FMA	25°	29°	VERTICAL GROWTH PATTERN



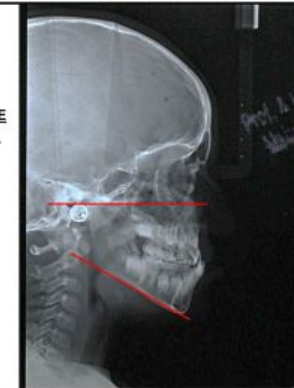

Cephalometric

PARAMETER	MEA N	PRE	INFERENCE
Lower Incisors to N-B (angle)	22°	30°	Proclined lower incisors
Lower Incisor to N-B (mm)	4mm	5mm	Protruded lower incisors





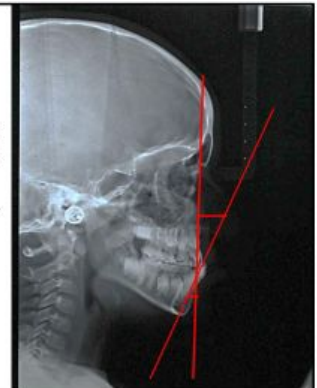

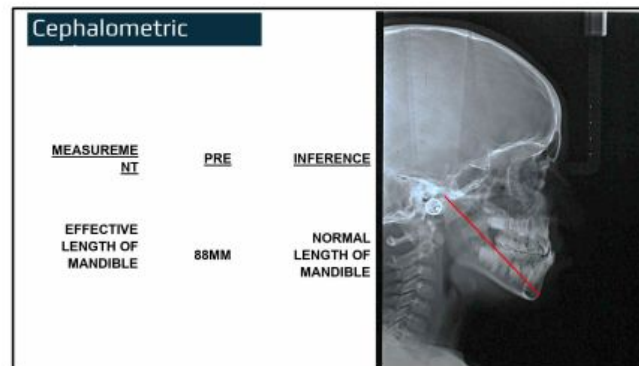

Case Summary

- A 9 years old female patient presented with chief complain of irregularly placed upper front teeth.

Intra oral examination

Molar relation

Right side: Class I
Left side: Class I

- Constricted maxilla
- Anterior crossbite, Palatally placed -12, Missing- 22

No. of teeth present

6EDC21	1CDE6
6EDC21	12CDE6

Radiographic analysis

- Cephalometric analysis
- Shows Class III skeletal base, vertical growth pattern.

Diagnosis

According to LAHSHAL classification [....hAL] i.e it was a case of left unilateral complete cleft lip and alveolus, with an incomplete unilateral cleft palate. The patient had an Angle's Class I type 3 malocclusion on a Class III skeletal base with a retrognathic maxilla, retroclined and retruded upper incisors, proclined and protruded lower incisors, overjet of -4 mm, missing 22, and a palatally placed 12. Additionally, the patient exhibited a vertical growth pattern.

Problem List and Treatment Objectives

PROBLEM LIST	TREATMENT OBJECTIVES
Retrognathic maxilla	Orthognathic maxilla
Retroclined upper and proclined & protruded lower incisors	To achieve normal inclination of upper and lower anteriors
Reverse overjet and overbite	To achieve normal overjet and overbite



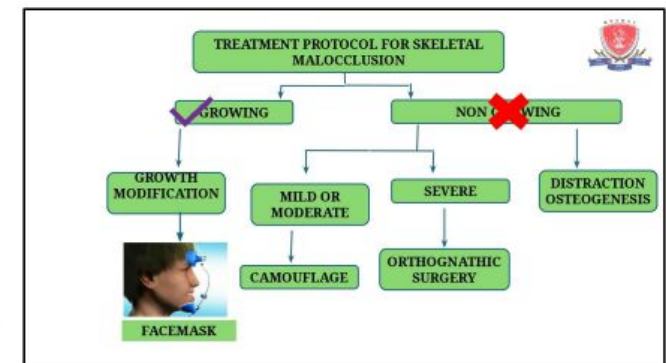

Treatment plan- Phase I

YEAR 2016-2018

- Rapid maxillary expansion using hyrax appliance
- Face mask therapy

Failure to achieve positive overjet

- Patient was not very compliant.
- Soft tissue pressure, impeding the forward movement of the maxilla.

Dr. Karan Bajaj
Prof & Head, Orthodontics & Maxillofacial Orthodontics
All India Institute of Medical Sciences & Hospital
RSC - 110027

Treatment plan- Phase II

YEAR 2019

- Orthodontics + Surgical correction

Pre Surgical Orthodontics YEAR 2019-2022

Pre surgical Orthodontics

- Fixed mechanotherapy MBT prescription (0.22" slot MBT bracket)
- Alignment and leveling - : 0.012 NITI, 0.014NITI ,0.016 NITI, 0.018NITI, 0.017×0.025 NITI, 0.019×0.025 NITI, 0.017×0.025 SS, 0.019×0.025 SS
- Decompensation
- Arch coordination

Intraoral photograph

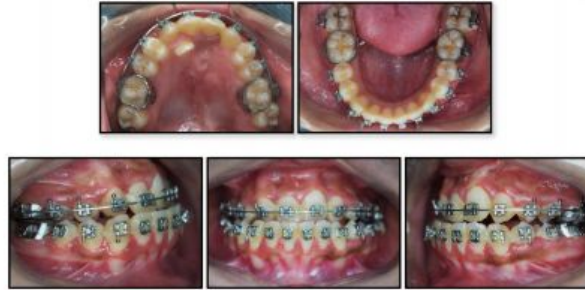

Pre surgical planning

1) Surgical Cephalometric Prediction Tracing

2) Model

3) Splint



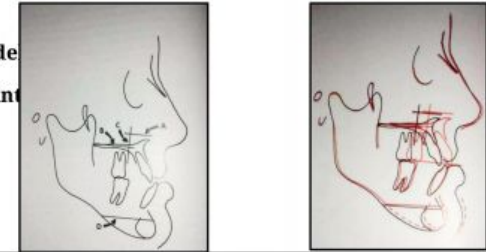

Pre surgical planning

1) Surgical Cephalometric Prediction Tracing

2) Model Surgery

3) Splint



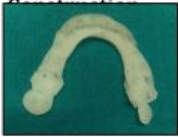

Final



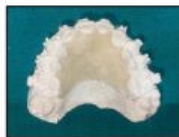

Stabilizing

Orthognathic Reconstructive Surgery YEAR 2024

Lefort I maxillary advancement, 12 extracted



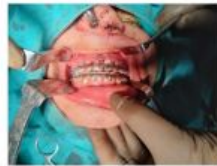

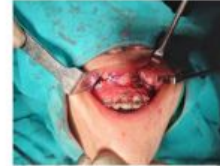

Post surgical orthodontic treatment

1) Intermaxillary elastics

2) Routine finishing procedure

3) Retention: Upper Hawley's retainer

Fixed bonded retainers in lower arch.

Results



Pre
-Treatment
2016



Pre Surgical
2022



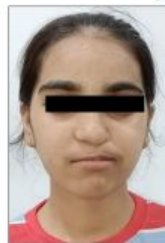

Post Surgical
2024

Smiling photos



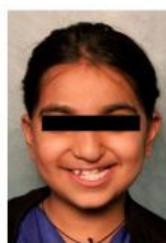

Pre
-Treatment



Pre Surgical



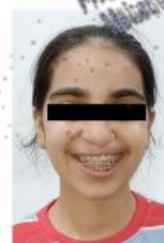

Post Surgical

Profile photo



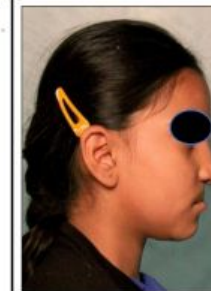

Pre
-Treatment



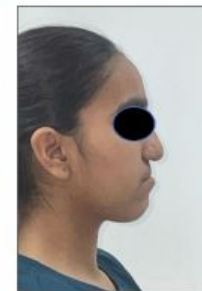

Pre Surgical



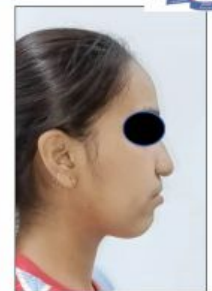

Post Surgical



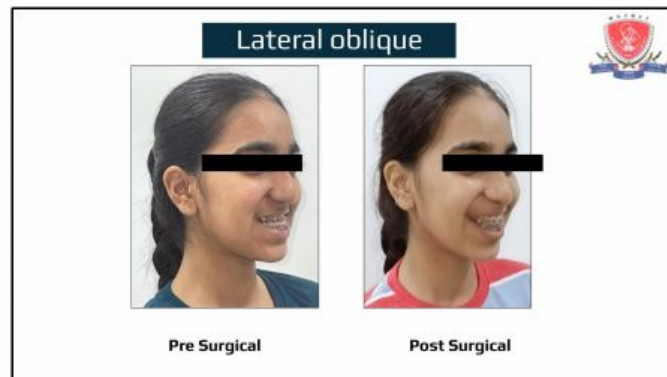

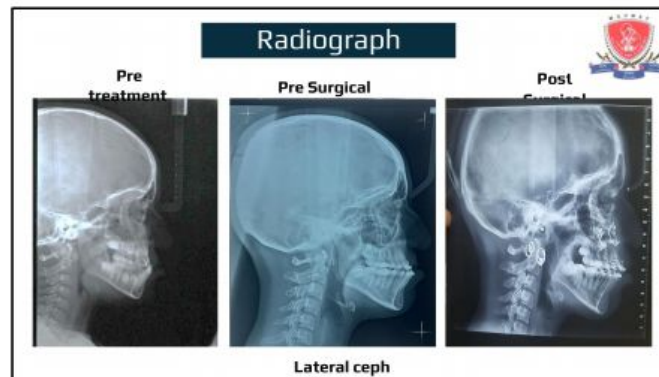

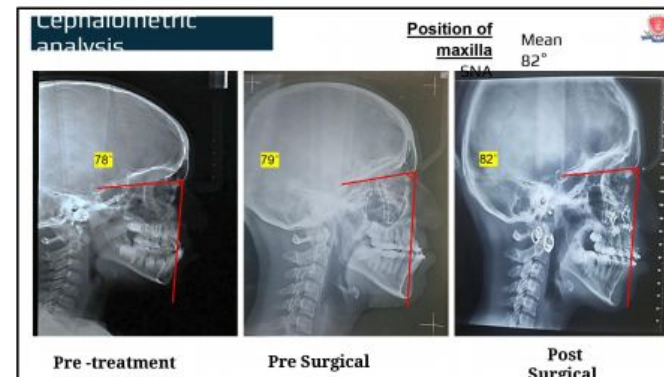

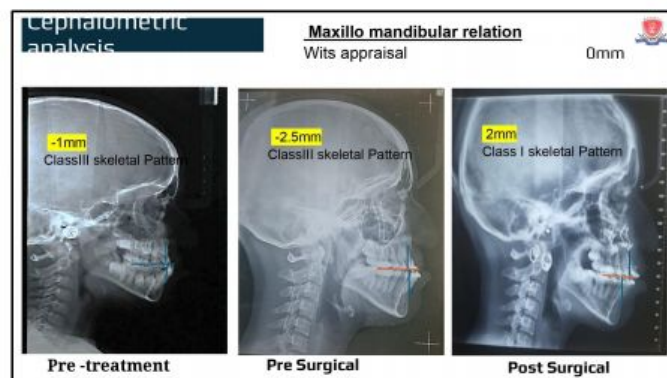

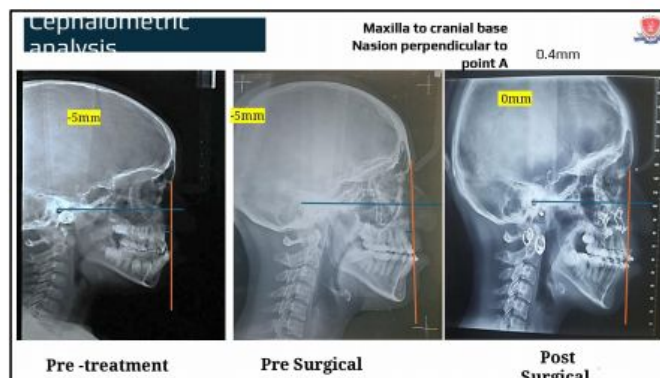

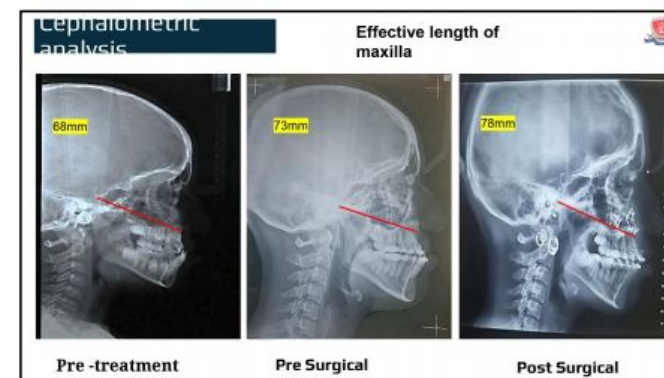

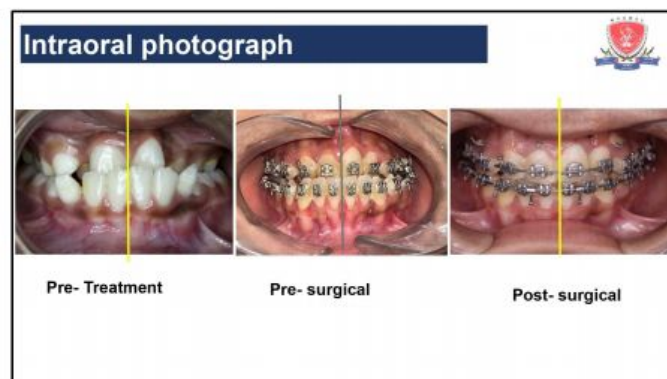

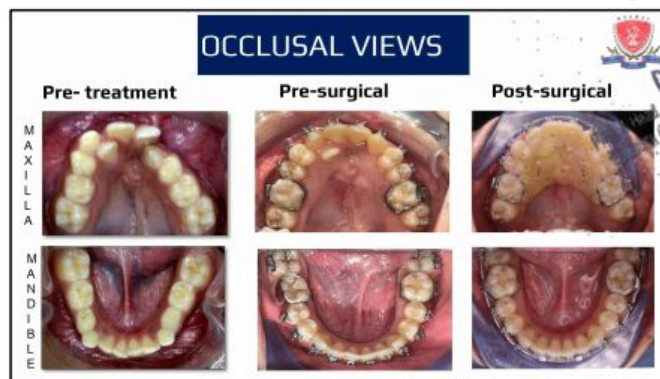

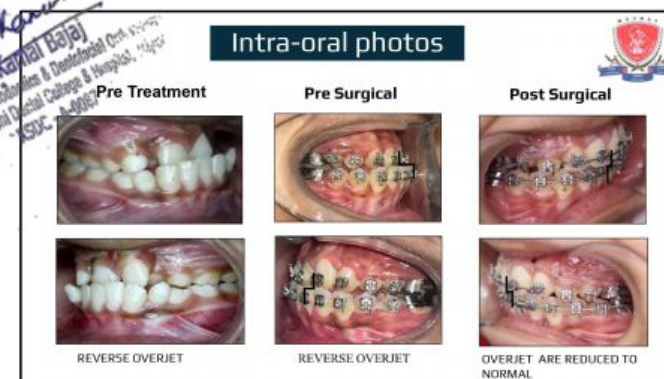

Superimposition



Pre-treatment

Post-treatment

Current status of the patient -settling with intermaxillary elastics



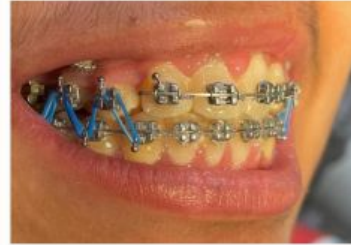

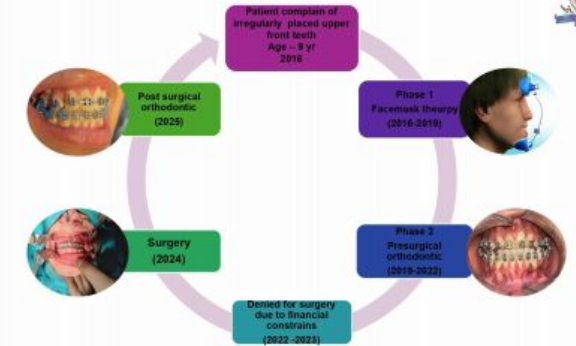

TAKE AWAY MESSAGE



Thank You



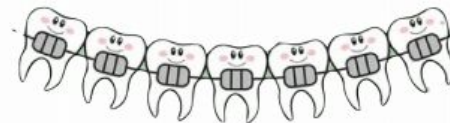

Kanur
Dr. Kamal Bajaj
Prof. & Head, Orthodontics & Dentofacial Orthognathic Surgery
Mahatma Gandhi Dental College & Hospital, Mayapuri
RSDC - A-0067



Mahatma Gandhi Dental College & Hospital

MAHATMA GANDHI UNIVERSITY OF MEDICAL SCIENCES & TECHNOLOGY, JAIPUR
(Sponsoring Body : India Education Trust)

RIICO Institutional Area, Sitapura, Tonk Road, JAIPUR - 302 022 (Raj.) INDIA
Phone : 0141-2770300, 3292139 • Fax : 0141-2770326
email : principal.dental@mgumst.org

Date: 05/03/2025

29th DENTAL COMBINED ROUND (DCR)

on
"Rehabilitation of Cleft Lip and Palate"

Presenting Dept.: Orthodontics and Dentofacial Orthopedics

Staff Attendance Sheet

S.NO.	NAME	DESIGNATION	SIGNATURE
1.			
2.			
3.	Dr Narendra Padiyar U	Principal and Dean, Professor and Head, Dept of Prosthodontics and Crown and Bridge	
4.	Dr Deepak Raisingani	Professor and Head, Dept of Conservative Dentistry & Endodontics	
5.	Dr Sumanth Prasad	Professor and Head, Department of Public Health Dentistry	
6.	Dr Anshuman Jamdade	Professor and Head, Department Oral medicine and Radiology	
7.	Dr Anant Nigam	Professor and Head, Department of Pediatric & Preventive dentistry	
8.	Dr Kamal Bajaj	Professor and Head, Department of Orthodontics & Dentofacial Orthopedics	
9.	Dr Ashish Yadav	Professor and Head, Department of periodontology	
10.	Dr Vikas K. Singh	Professor and Head, Department Oral & maxillofacial surgery	
11.	Dr Manish Jain	Professor and Head, Department of Oral Pathology & Microbiology	
12.	Dr. Mridula Trehan	Prof. Ortho	
13.	Dr Siddharth Mehta	Prof. Ortho	

Dr. Kamal Bajaj
Prof. & Head, Orthodontics & Dentofacial Orthopedics
Mahatma Gandhi Dental College & Hospital, Jaipur
RISDC - A-0087

14.	Dr. Dileep Soni	Dept of Cons. & Endo	Dr. Dileep Soni
15.	Dr. Gaurang Thakur	Reader, Dept of Perio	Dr. Gaurang Thakur
16.	Dr. Saral Singh	St. Dept of Perio	Saral
17.	Dr. Meenakshi	Prof. Dept. of Perio	my
18.	Dr. Anurita Kumari	Dept of Perio Senior Lecturer	Anurita
19.	Dr. Ranal Mathur	Dr. Lecturer, Ortho	Ran
20.	Dr. Gabe Aggarwal	Professor, Ortho	G
21.	Dr. Lokesh Sharma	Dr. Lecturer, Orthodontics	Lokesh
22.	Dr. Shrinendra	Perio	Shrinendra
23.			
24.			
25.			
26.			
27.			
28.			
29.			
30.			
31.			
32.			
33.			
34.			
35.			
36.			
37.			
38.			

Kamal
Dr. Kamal Bajaj
 Prof. & Head, Orthodontics & Dental Surg.
 Dr. Kamal Bajaj College & Hospital, Jaipur.
 2017



Mahatma Gandhi Dental College & Hospital

MAHATMA GANDHI UNIVERSITY OF MEDICAL SCIENCES & TECHNOLOGY, JAIPUR
(Sponsoring Body : India Education Trust)

RIICO Institutional Area, Sitapura, Tonk Road, JAIPUR - 302 022 (Raj.) INDIA
Phone : 0141-2770300, 3292139 • Fax : 0141-2770326
email : principal.dental@mgumst.org

Date: 05/03/2025

29th DENTAL COMBINED ROUND (DCR) on "Rehabilitation of Cleft Lip and Palate"

Presenting Dept.: Orthodontics and Dentofacial Orthopedics

Post-Graduate Attendance Sheet

S.NO.	DEPARTMENT	S.NO.	NAME OF POST-GRADUATE	SIGNATURE
1.	Oral Medicine And Radiology	1	Kanishka Singh	
		2	Monika Gupta	Monika
		3	Saurabh Kanawa	Saurabh.
		4	Reeya Garg	Reeya
2	Oral And Maxillofacial Surgery	5	Aayushi Agarwal	
		6	Krati Jajani	
		7	Mahima Jain	
		8	Chokshi Krupa	
		9	Tara Chand	
		10	Pooja Sharma	
		11	Samiksha Pamnani	
		12	Pooja Meena	
		13	Divesh Jain	
		14	Avni Singh	
		15	Hetal Vaya	
		16	Kshitij Kumawat	
		17	Sanjeevani	
		18	Shalu Choudhary	
		19	Swati Verma	
		20	Rajbir Kaur	
3				

Kamal
Dr. Kamal Bajaj
Prof. & Head, Orthodontics & Dentofacial Orthopedics
Mahatma Gandhi Dental College & Hospital, Jaipur

	Prosthodontics And Crown & Bridge	21	Naman Goyal	
		 22	Poonjee Gupta	
		23	Ayushi Goyal	
		 24	Khandhedia Harsh Jayeshkumar	
		 25	Rishika Singh	
		26	Sanya Dayma	
		 27	Patil Shweta Narendra Kumar	
		 28	Khushboo Meena	
		 29	Sheetal Vijay	
		 30	Akanksha Verma	
		 31	Muskan Malik	
		 32	Nandini Sharma	
		 33	Prachi Singh	
		 34	Shruti Ashok Rathod	

4	Conservative Dentistry & Endodontics	35	Sohan Sharma L	
		 36	Chanchal Meena	
		37	Ruchi Chandak	
		38	Poorva Sharma	
		 39	Anshum Jain	
		40	Kusum Meena	
		41	Praveen Singh Chauhan	
		 42	Sakshi Bilaiya	
		43	Vookanti Venkat Ramana Reddy	
		44	Mohit Kumar Jyotiyana	
		 45	Anusha Saxena	
		 46	Khushi Bhargava	
		47	Kiran Gurdasani	
		 48	Saumya Kanode	
		 49	Mutyalarwar Sunaina Shanka Shankar	


Dr. Kamal Bajaj
 Prof. & Head, Orthodontics & Dentofacial Orthopedics
 Jaipur Dental College & Hospital, Jaipur
 MSc - A-2087

5	Paediatrics & Preventive Dentistry	50	Vipul Sharma	<i>Vipul</i>
		51	Simran Vangani	
		52	Vritika Singh	<i>Vritika</i>
		53	Ghawate Nikhil Dattatraya	<i>Nikhil</i>
		54	Mrunal Milind Bandiwar	<i>Bandiwar</i>
		55	Harsha Patni	
		56	Riya Bafna	<i>Riya</i>
		57	Surbhi Surana	<i>Surbhi</i>
		58	Anugya Jain	<i>Anugya</i>
		59	Muskan Rathore	<i>Muskan</i>
		60	Sanjana Verma	
		61	Sanika Pravin Rathi	<i>Sanika</i>
		62	Khushboo Parihar	<i>Khushboo</i>
		63	Sanchi Pramod Meshram	
		64	Aditi Choudhary	<i>Aditi</i>
6	Periodontology	65	Hemant Sharma	
		66	Shashidhar Ojha	<i>Shashidhar</i>
		67	Vaishali Sharma	
		68	Pooja Shukla	<i>Pooja</i>
		69	Srashti Katiyar	
		70	Priyanka Pawar	
		71	Aakanksha	<i>Aakanksha</i>
		72	Abhivyakti Rajput	
		73	Keertika Rathore	
7	Orthodontics & Dentofacial Orthopaedics	74	Priyanka Agarwal	<i>Priyanka</i>
		75	Mausham Chaudhary	<i>Mausham</i>
		76	Harshita Gautam	<i>Harshita</i>
		77	Soni Hitesh Kumar	<i>Soni</i>
		78	Pallavi Goswami	<i>Pallavi</i>
		79	Modak Ankur Rahul	<i>Modak</i>
		80	Heena Khan	<i>Heena</i>
		81	Richa Sharma	<i>Richa</i>

Kamal
Dr. Kamal Bajaj
 Prof. & Head, Orthodontics & Dentofacial Orthopaedics
 Jai Dental College & Hospital, Jaipur
 JDC - 40087

		82	Mantrishna Sarma	Mantrishna
		83	Nivita Jewaria	Nivita
		84	Adarsh	Adarsh
		85	Divyansh Raghav	
		86	Pooja Sharma	Pooja Sharma
		87	Rashmi Upadhyay	Rashmi
		88	Sanya Mathur	Sanya

Kamal
Dr. Kamal Bajaj
 Prof. & Head, Orthodontics & Dentofacial Orthopedics
 Mahatma Gandhi Dental College & Hospital, Jaipur
 RSDC - A-0087



Mahatma Gandhi Dental College & Hospital

(A UNIT OF MAHATMA GANDHI UNIVERSITY OF MEDICAL SCIENCES & TECHNOLOGY)

RIICO Institutional Area, Sitapura, Tonk Road, JAIPUR - 302 022 (Raj.) INDIA



DENTAL COMBINED ROUNDS (DCR)

CERTIFICATE OF APPRECIATION

This is presented to Dr. Harshita Gautam of Department of
Orthodontics & Dentofacial Orthopedics for making a Presentation in Dental Combined Rounds

on 5th March, 2025


Dr. Anshuman Jamdade

Professor & Head
Dept. of Oral Medicine & Radiology
Convenor, Dental Combined Rounds.


Dr. Narendra Padiyar U

Principal & Dean
MGDCH, Jaipur


Dr. V. K. Kapoor

Pro-Vice Chancellor
MGUMST



Mahatma Gandhi Dental College & Hospital

(A UNIT OF MAHATMA GANDHI UNIVERSITY OF MEDICAL SCIENCES & TECHNOLOGY)

RIICO Institutional Area, Sitapura, Tonk Road, JAIPUR - 302 022 (Raj.) INDIA



DENTAL COMBINED ROUNDS (DCR)

CERTIFICATE OF APPRECIATION

This is presented to Dr. Richa Sharma of Department of
Orthodontics & Dentofacial Orthopedics for making a Presentation in Dental Combined Rounds

on 5th March, 2025


Dr. Anshuman Jamdade

Professor & Head
Dept. of Oral Medicine & Radiology
Convenor, Dental Combined Rounds.


Dr. Narendra Padiyar U

Principal & Dean
MGDCH, Jaipur


Dr. V. K. Kapoor

Pro-Vice Chancellor
MGUMST